Caso clinico 1



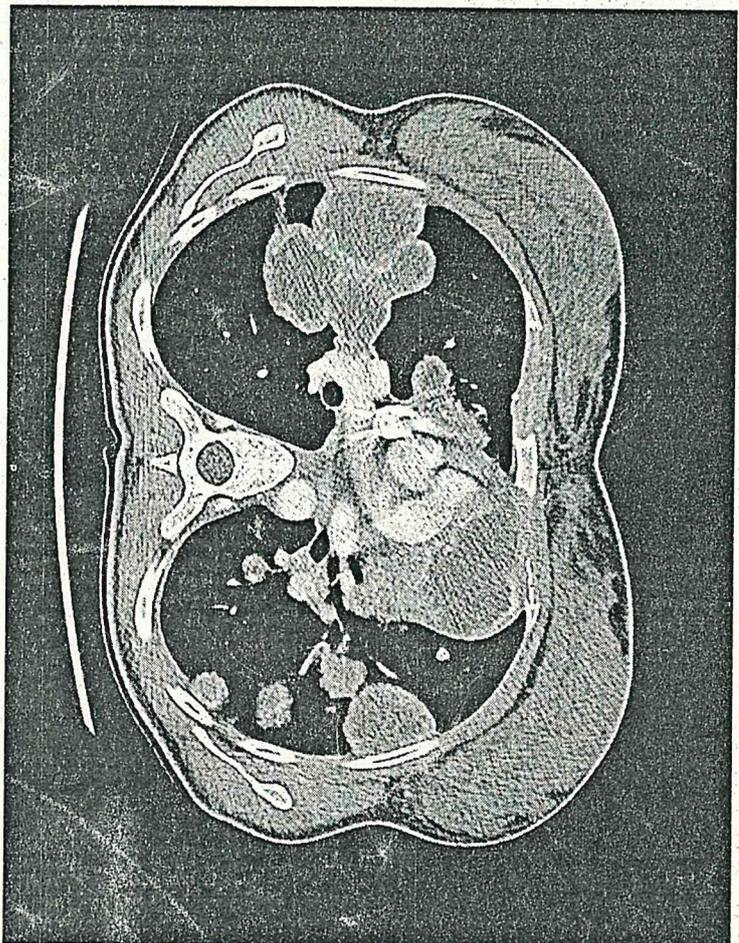

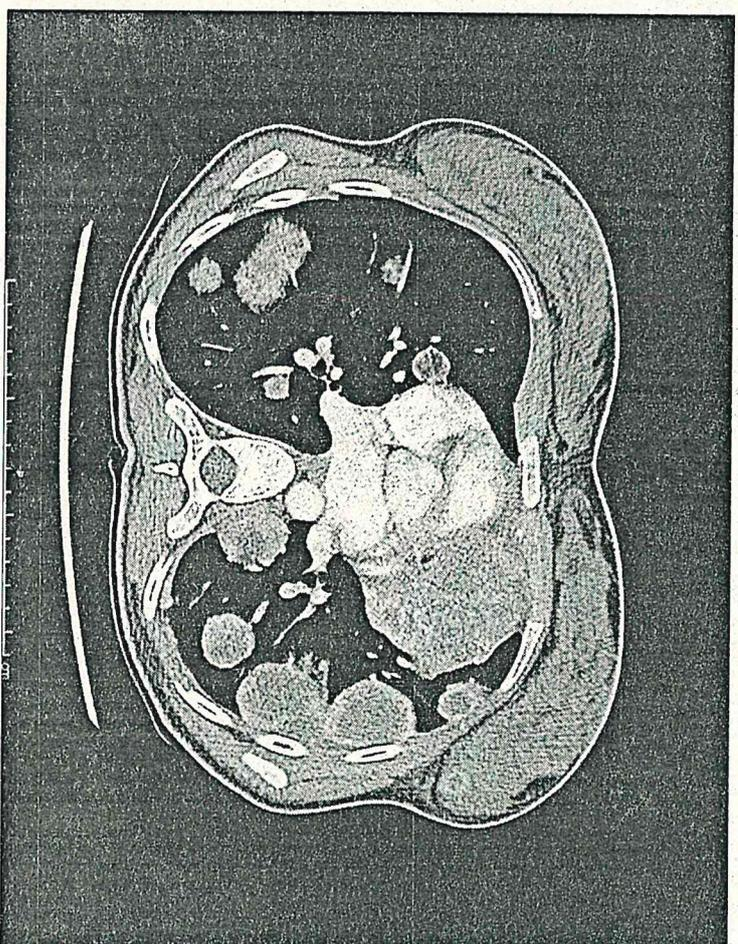

Info: donna, 25 anni, comparsa di dispnea, tosse, tachicardia, sudorazioni, senza febbre, agli esami leucocitosi neutrofila, non responsiva a terapia antibiotica (TAC)

Caso clinico 2



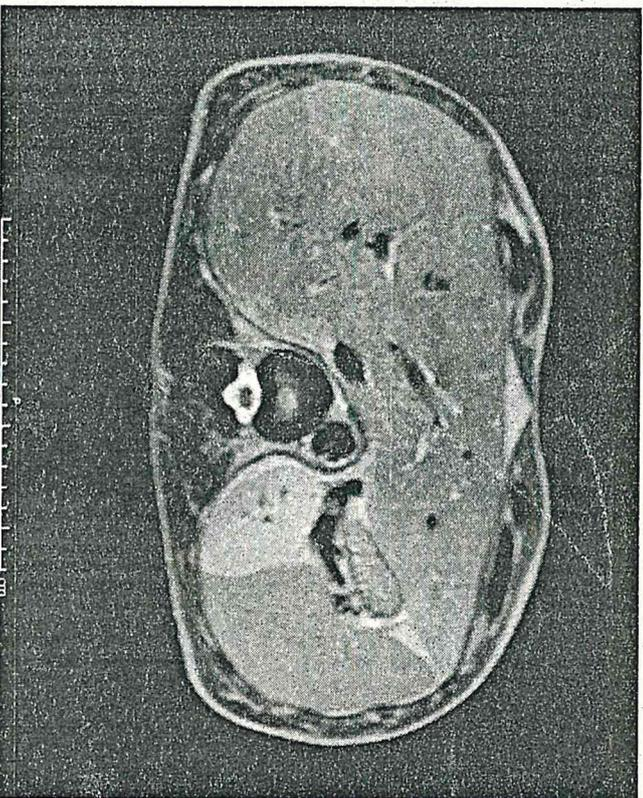

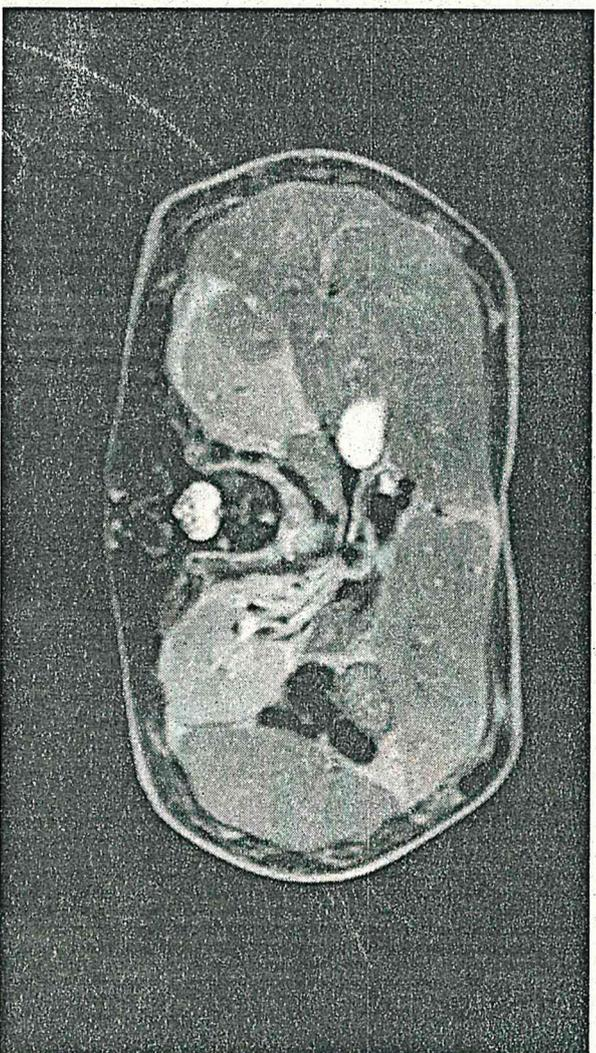

Info: uomo, 44 anni, sudorazioni, febbre, anemizzazione, rialzo VES/PCR
(RNM addome)



Caso Clinico 3

Info: paziente di 74
anni, ex fumatore.
Riscontro casuale in
corso di angioplastica
(TAC/PET)

